

CASE REPORT

MORTALITY FROM SEPTIC SHOCK IN A DENGUE INFECTED PATIENT: A CASE REPORT

Jih-Jin Tsai^{1,2,3}, Min-Han Hsieh², Li-Teh Liu⁴, Hui-Mien Hsiao⁵
and Guey Chuen Perng^{5,6,7}

¹Tropical Medicine Center, ²Division of Infectious Diseases, Department of Internal Medicine, Kaohsiung Medical University Hospital, ³School of Medicine, College of Medicine, Kaohsiung Medical University, Kaohsiung; ⁴Department of Medical Laboratory Science and Biotechnology, College of Medicine and Life Science, Chung-Hwa University of Medical Technology, Rende, Taiwan; ⁵Department of Pathology and Laboratory Medicine, Emory Vaccine Center, Emory University School of Medicine, Atlanta, GA, USA; ⁶Department of Microbiology and Immunology, ⁷Center of Infectious Diseases and Signaling Research, National Cheng Kung University, Medical College, Tainan, Taiwan

Abstract. Dengue infection can be associated with secondary infections which may be challenging to recognize due to the overlap with the symptoms of dengue infection. We report here the case of a 48 year old Chinese female with dengue fever with a fatal secondary bacterial infection due to *Enterococcus faecium*.

Keywords: dengue, complications, hemorrhage, *Enterococcus faecium*

INTRODUCTION

Dengue is an important vector-borne human disease in tropical and subtropical regions. Currently, there is no available preventive vaccine or therapeutic treatment for dengue infection. Supportive care is the current method of managing this disease. The nonspecific symptoms and signs of this disease make it sometimes difficult to diagnose and manage. Dengue infection may be associated with

bone marrow (BM) suppression (Bierman and Nelson, 1965). Patients may seek help late in the illness when the clinical presentation and diagnosis may be more challenging (Tsai *et al*, 2012). Although secondary infections in dengue infected patients have been documented (Lee *et al*, 2005; Chai *et al*, 2007; Ong *et al*, 2007; Larbcharoensub *et al*, 2011; Lee *et al*, 2012), they may be difficult to diagnose and their extent is unclear. We describe a fatal case of such a patient.

Correspondence: Dr Jih-Jin Tsai, Tropical Medicine Center, Kaohsiung Medical University Hospital, 100, Tzyou 1st Rd, Kaohsiung 80756, Taiwan.

E-mail: jijits@cc.kmu.edu.tw or jijits2@gmail.com

CASE REPORT

A 48 year old Chinese female presented to the hospital with fever, malaise, rhinorrhea, sore throat, and poor appetite

Table 1
Laboratory results of patient.

Date	12/8	12/11	12/12	12/14	12/15	12/16	12/17	Normal range
DOI	2	5	6	8	9	10	11 (expired)	
Platelets (x1,000/ μ l)	97	36	48		158	256		150-400
WBC (/ μ l)	4,900	8,200	12,800		11,300	22,100		4,000-11,000
CRP (mg/l)	32.64				5	6.12		< 5
SGPT (IU/l)	256	99			41	1,384		< 40
SGOT (IU/l)	454	128			51	6,491		< 40
PT (INR)		1.0				3.7		0.85-1.15
PTT (seconds)		36.8				49.2	56.4	24-36.8
		(c:28.5)				(c:28.5)	(c:28.2)	
BNP (pg/ml)						393		<100
D-dimer (mg/l)						11.01		<0.55
Fibrinogen (mg/dl)						54		170-410
Haptoglobin (mg/dl)							<5.83	36-195
Uric acid (mg/dl)						18.9		2.6-7.2
Stool OB				N		3+		

DOI, day of illness; SGPT, serum glutamic-pyruvic transaminase; SGOT, serum glutamic oxaloacetic transaminase; PT, prothrombin time; PTT, partial thromboplastin time; c, healthy control; OB, occult blood; IU, international units; INR, international normalized ratio; BNP, brain natriuretic peptide; N, negative.

for 2 days. She had a past medical history of diabetes mellitus, hypertension, ischemic heart disease and renal failure, for which she had been receiving hemodialysis for nearly three years. She had suffered a non-ST elevation myocardial infarction one year previously. On physical examination, she had a fever of 37.8°C, a blood pressure of 161/89 mmHg, a pulse rate of 88/min and a respiratory rate of 20/min. She had no rash or gastrointestinal symptoms.

Laboratory investigations revealed an elevated C-reactive protein (32.64 mg/ml), an elevated aspartate aminotransferase level (454 IU/l), an elevated alanine aminotransferase level (256 IU/l), a leukocyte count of 4,900 cells/mm³ with 73.9%

neutrophils, and a platelet count of 97,000 cells/mm³ (Table 1). Chest x-ray revealed borderline cardiomegaly. A single blood culture and influenza test were both negative. Computerized tomography of the abdomen revealed a fatty liver, cholelithiasis and evidence of an intraabdominal infection but no abscess formation. Intravenous ceftriaxone and metronidazole were empirically administered (Table 2).

On the fifth day of illness, she was afebrile but her platelet count rapidly declined (Table 1). Because of a recent diagnosis of dengue fever in her neighborhood, she was tested for dengue infection on the sixth day of illness. She had a positive test for dengue IgG but negative test for dengue RNA with a RT-PCR, a

Table 2
Clinical management.

Date	12/8	12/11	12/12	12/14	12/15	12/16	12/17
DOI	2	5	6	8	9	10	11 (expired)
Resuscitation						X	
Antibiotics		IV: ceftriaxone 2g Q12h per day for 6 days; metronidazole 500 mg (3X per day) for 6 days; followed by unasyn 375 mg 1#Q12h for 1 day				IV: antibiotics after resuscitation: piperacillin + tazobactam	
Hemodialysis	X				X		
Chest x-ray	X						
Abdominal CT	X						
Abdominal ultrasound	X			X			
Blood culture	N						<i>Enterococcus faecium</i>
Dengue test			RT-PCR, NS1 antigen, and IgM were negative; IgG+			IgG+Confirmed: dengue virus infection	

DOI, day of infection; N, negative.

negative test for dengue, non-structural protein 1 (NS1), a negative test for dengue IgM. An acute dengue infection was confirmed by a four-fold increase in dengue IgG titer with the second sample (day 10 of illness), using the standard dengue IgG test recommended by the Taiwan CDC (Shu *et al*, 2003). The patient had clinical improvement and an increase in her platelet counts between day 6 and 9 of illness; therefore the antibiotics were discontinued on day 9 of her illness.

On the evening of the 9th day, the patient passed tarry stool after hemodialysis. The next morning, the patient lost consciousness. The patient was suspected of having an acute myocardial infarction. Laboratory investigations revealed a higher hematocrit level but the CK-MB and Troponin I were within normal limits.

The brain natriuretic peptide was elevated (Table 1). The patient developed sudden cardiac arrest and she was successfully resuscitated. A chest x-ray revealed only increased pulmonary vascularization.

A peripheral blood smear obtained on the 10th day of illness showed hemophagocytosis (Fig 1A), a high D-dimer, a low fibrinogen level and prolonged PT and PTT, indicating disseminated intravascular coagulation. The stool for occult blood was positive. Due to the low amount of haptoglobin in the circulation, hemolysis was suspected. The patient also had a high uric acid level but no history with gouty arthritis. The patient was dialyzed, and started on piperacillin-tazobactam.

The patient developed shock and *Enterococcus faecium* was recovered from two sets of blood cultures on the 11th day

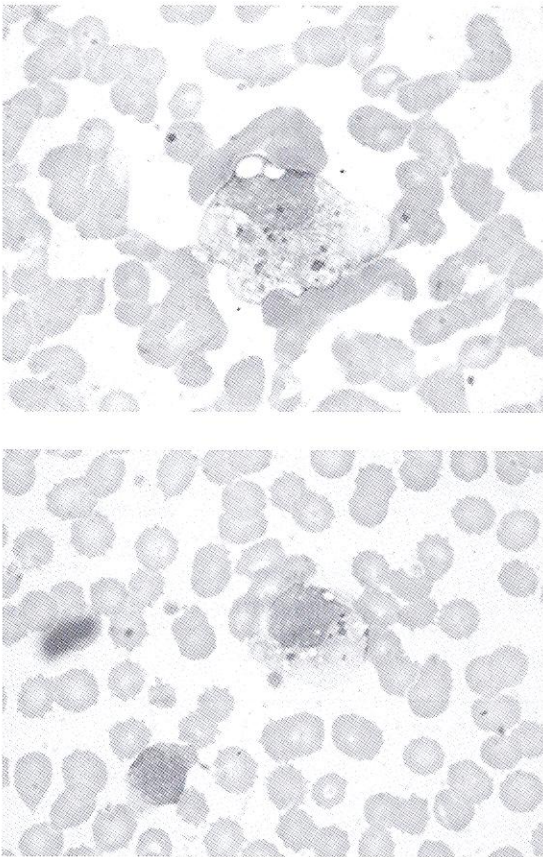

Fig 1—Peripheral blood smear. (A) Hemophagocytosis in a blood smear obtained on the 10th day of illness. Numerous cellular debris and platelets are seen in the cytoplasm of activated macrophage/monocytes (Wright's stain), 1,000X. (B) Cytokine levels obtained on the 6th and 10th days of illness.

of illness. This *E. faecium* was sensitive to streptomycin, teicoplanin, tigecycline, vancomycin and linezolid. Endotoxin levels were measured in sequential serum samples using a commercial endotoxin assay kit (GenScript, Piscataway, NJ). No endotoxin was detected in the serum samples collected on days 5 and 6, but high levels of endotoxin were found on days 10

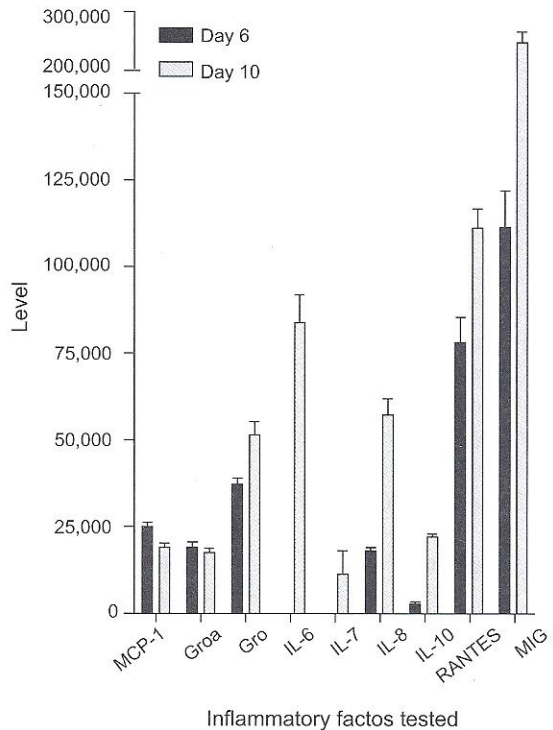

Fig 2—Inflammatory factor levels on days 6 and 10.

and 11 (2.25 and 1.5 EU/ml, respectively). Interleukin (IL)-6, IL-7, IL-8, IL-10, and Monokine Induced by Interferon gamma; also known as CXCL-9 (MIG), were elevated days 6-10, but were especially high on day 10 (Fig 2). The clinical picture and laboratory findings suggest sepsis with DIC, combined with hypovolemia from a gastrointestinal bleeding and a sudden increase in cytokines resulted in a cardiac arrest.

DISCUSSION

This case shows the complexity of managing a case of dengue infection with sepsis. Although dengue IgG was positive, dengue viral RNA, dengue IgM and

dengue NS1 antigen were all negative. A difficult challenge is timely diagnosis to enable prompt, appropriate treatment. Most patients do not seek health care at the first sign of a febrile illness (Tsai *et al*, 2012). This patient did not develop a high grade fever. There are several possible reasons for this: the hemodialysis reduced the likelihood of fever, there was some fluctuation in the temperature at the time it was measured, and the immunocompromised state of the patient prevented a febrile response. Bleeding, shock and multiorgan failure are common in severe dengue infections.

The factor that influenced the clinical picture in this case was the sepsis caused by *Enterococcus faecium*. Enterococci are facultatively anaerobic, gram-positive cocci, commensal to the gastrointestinal tract. In recent years, it has been reported as a major cause of nosocomial infections with a high mortality rate (Jett *et al*, 1994; Johnson, 1994; Suffredini and Munford, 2011). Reports suggest dengue patients are more vulnerable to blood-stream invasion by bacteria from the intestinal tract (Lee *et al*, 2005; Ong *et al*, 2007; Lee *et al*, 2012). Bone marrow suppression caused by the dengue virus (Bierman and Nelson, 1965) may have increased the likelihood of more severe sepsis due to the *Enterococcus faecium*. Dengue endotoxemia has been detected on the day of maximal vascular permeability in 50% of patients with severe dengue infection (Usawat-tanakul *et al*, 1986). Enterococcal bacteria can cause sepsis following translocation from the gut in animal models (Mason *et al*, 2011) and produce a bacterial toxin that can induce large transendothelial cell macroaperture tunnels, rupturing the host endothelial barrier, leading to bacterial dissemination (Maddugoda *et al*, 2011). Bacteria in damaged guts may leak into

circulation and cause sepsis. The levels of lipopolysaccharide in serum of dengue patients have been correlated with disease severity (van de Weg *et al*, 2012). This hypothesis needs to be further explored.

Hemophagocytic activity may contribute to abnormal cytokine production (My *et al*, 2010), which can be a hallmark of lethal bacterial infections. Unusual cytokine responses (Papasian *et al*, 2002) and high fatality rates have been documented in patients who have received hematopoietic stem cell transplants and have developed hematological disorders resulting from enterococcal infections (Almyroudis *et al*, 2005; Todeschini *et al*, 2006; Fossati *et al*, 2010; Suffredini and Munford, 2011).

The patient's underlying diseases likely contributed to the fatality in this case. Bacterial infections have been documented in dengue patients (Wang *et al*, 2007; Araujo *et al*, 2010; Larbcharoensub *et al*, 2011), but the role of secondary enterococcal infections in dengue infections is unknown. Bone marrow suppression, along with impairment of humoral and cellular immunity, has been documented in dengue patients, but its clinical significance is unclear.

The death of this patients was unexpected, especially after the initial clinical improvement. The cause of death was sepsis due to enterococcal bacteremia with underlying dengue infection. The underlying diabetes mellitus type 2, chronic renal failure and ischemic heart disease were also contributing factors. Clinicians should be aware of the potential additive risks for gastrointestinal bleeding, ischemic heart disease in patients undergoing hemodialysis. Empiric antibiotics should be considered in dengue infected patients at high risk of developing bacteremia. A strong index of suspicion should be

maintained in dengue infected patients with immune suppression.

ACKNOWLEDGEMENTS

This study was supported by Emory start-up fund (GCP), and a grant from the Taiwan National Science Council (NSC 99-2745-B-037-002) (JJT).

REFERENCES

- Almyroudis NG, Fuller A, Jakubowski A, *et al.* Pre- and post-engraftment bloodstream infection rates and associated mortality in allogeneic hematopoietic stem cell transplant recipients. *Transpl Infect Dis* 2005; 7: 11-7.
- Araujo SA, Moreira DR, Veloso JM, Silva JO, Barros VL, Nobre V. Fatal staphylococcal infection following classic dengue fever. *Am J Trop Med Hyg* 2010; 83: 679-82.
- Bierman HR, Nelson ER. Hematodepressive virus diseases of Thailand. *Ann Intern Med* 1965; 62: 867-84.
- Chai LY, Lim PL, Lee CC, *et al.* Cluster of *Staphylococcus aureus* and dengue co-infection in Singapore. *Ann Acad Med Singapore* 2007; 36: 847-50.
- Fossati M, Cappelli B, Biral E, *et al.* Fatal vancomycin- and linezolid-resistant *Enterococcus faecium* sepsis in a child undergoing allogeneic haematopoietic stem cell transplantation for beta-thalassaemia major. *J Med Microbiol* 2010; 59: 839-42.
- Jett BD, Huycke MM, Gilmore MS. Virulence of enterococci. *Clin Microbiol Rev* 1994; 7: 462-78.
- Johnson AP. The pathogenicity of enterococci. *J Antimicrob Chemother* 1994; 33: 1083-9.
- Larbcharoen N, Aroonroch R, Kanoksil W, *et al.* Infection-associated hemophagocytic syndrome among patients with dengue shock syndrome and invasive aspergillosis: a case series and review of the literature. *Southeast Asian J Trop Med Public Health* 2011; 42: 1106-12.
- Lee IK, Liu JW, Yang KD. Clinical characteristics and risk factors for concurrent bacteremia in adults with dengue hemorrhagic fever. *Am J Trop Med Hyg* 2005; 72: 221-6.
- Lee IK, Liu JW, Yang KD. Fatal dengue hemorrhagic fever in adults: emphasizing the evolutionary pre-fatal clinical and laboratory manifestations. *PLoS Negl Trop Dis* 2012; 6: e1532.
- Maddugoda MP, Stefani C, Gonzalez-Rodriguez D, *et al.* cAMP signaling by anthrax edema toxin induces transendothelial cell tunnels, which are resealed by MIM via Arp2/3-driven actin polymerization. *Cell Host Microbe* 2011; 10: 464-74.
- Mason KL, Stepien TA, Blum JE, *et al.* From commensal to pathogen: translocation of *Enterococcus faecalis* from the midgut to the hemocoel of *Manduca sexta*. *mBio* 2011; 2: e00065-00011.
- My LT, Lien le B, Hsieh WC, *et al.* Comprehensive analyses and characterization of haemophagocytic lymphohistiocytosis in Vietnamese children. *Br J Haematol* 2010; 148: 301-10.
- Ong A, Sandar M, Chen MI, Sin LY. Fatal dengue hemorrhagic fever in adults during a dengue epidemic in Singapore. *Int J Infect Dis* 2007; 11: 263-7.
- Papasian CJ, Silverstein R, Gao JJ, Bamberger DM, Morrison DC. Anomalous role of tumor necrosis factor alpha in experimental enterococcal infection. *Infect Immun* 2002; 70: 6628-37.
- Shu PY, Chang SF, Kuo YC, *et al.* Development of group- and serotype-specific one-step SYBR green I-based real-time reverse transcription-PCR assay for dengue virus. *J Clin Microbiol* 2003; 41: 2408-16.
- Suffredini AF, Munford RS. Novel therapies for septic shock over the past 4 decades. *JAMA* 2011; 306: 194-9.
- Todeschini G, Tecchio C, Borghero C, *et al.* Association between *Enterococcus* bacteraemia and death in neutropenic patients with haematological malignancies. *J Infect* 2006; 53: 266-73.

- Tsai JJ, Liu LT, Chang K, *et al.* The importance of hematopoietic progenitor cells in dengue. *Therapeutic Adv Hematol* 2012; 3: 59-71.
- Usawattanakul W, Nimmannitya S, Sarabenja-wong K, Tharavanij S. Endotoxin and dengue haemorrhagic fever. *Southeast Asian J Trop Med Public Health* 1986; 17: 8-12.
- van de Weg CA, Koraka P, van Gorp EC, *et al.* Lipopolysaccharide levels are elevated in dengue virus infected patients and correlate with disease severity. *J Clin Virol* 2012; 53: 38-42.
- Wang CC, Liu SF, Liao SC, *et al.* Acute respiratory failure in adult patients with dengue virus infection. *Am J Trop Med Hyg* 2007; 77: 151-8.